Muscular System Anatomy

Anterior

Anterior



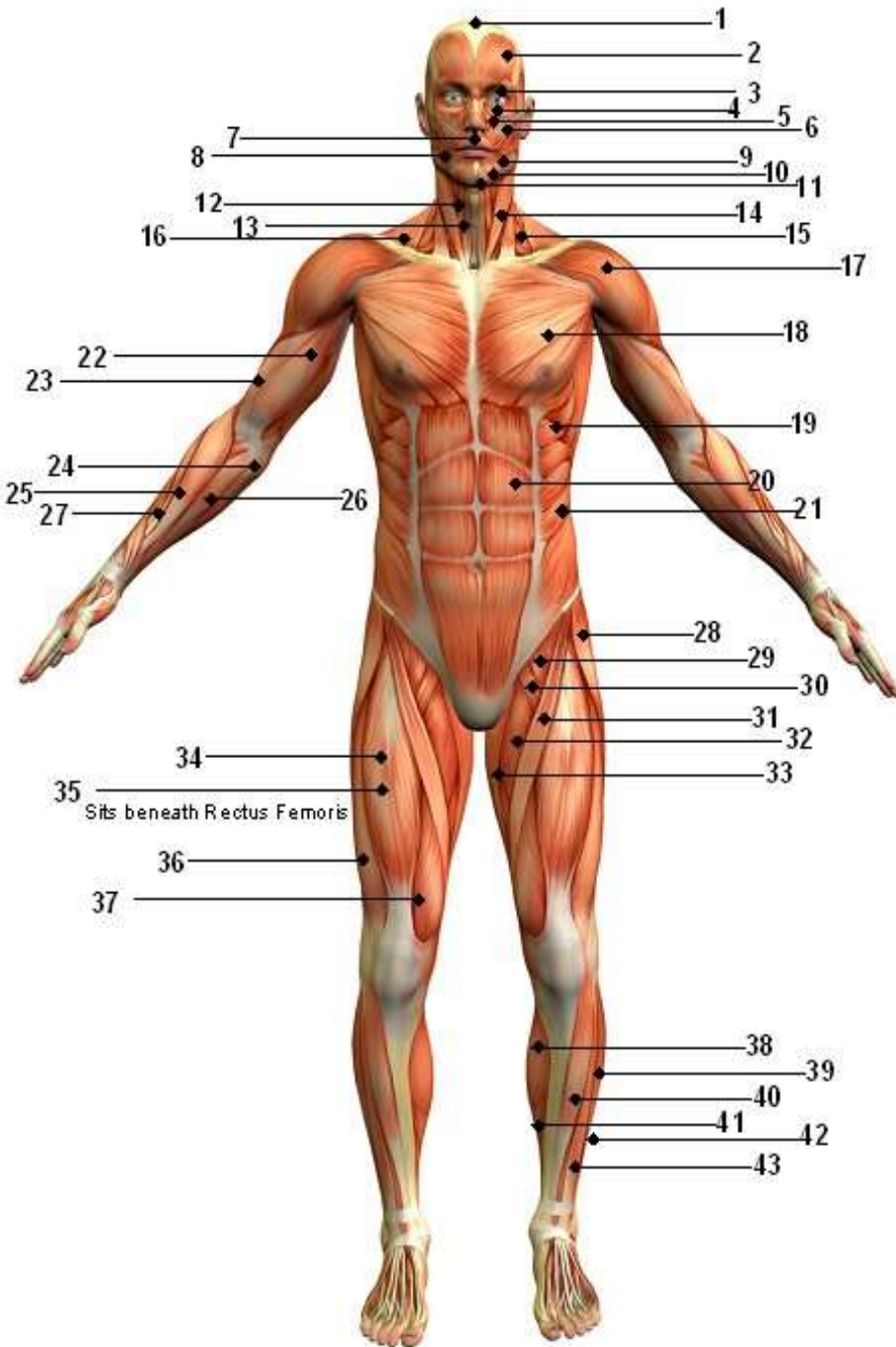

1. Galea Aponeurotica
2. Epicranius
3. Orbicularis Oculi
4. Nasalis
5. Levator Labii Superioris
6. Zygomaticus Major & Minor
7. Orbicularis Orbis
8. Risorius
9. Depressor Anguli Oris
10. Depressor Labii Inferioris

Anterior



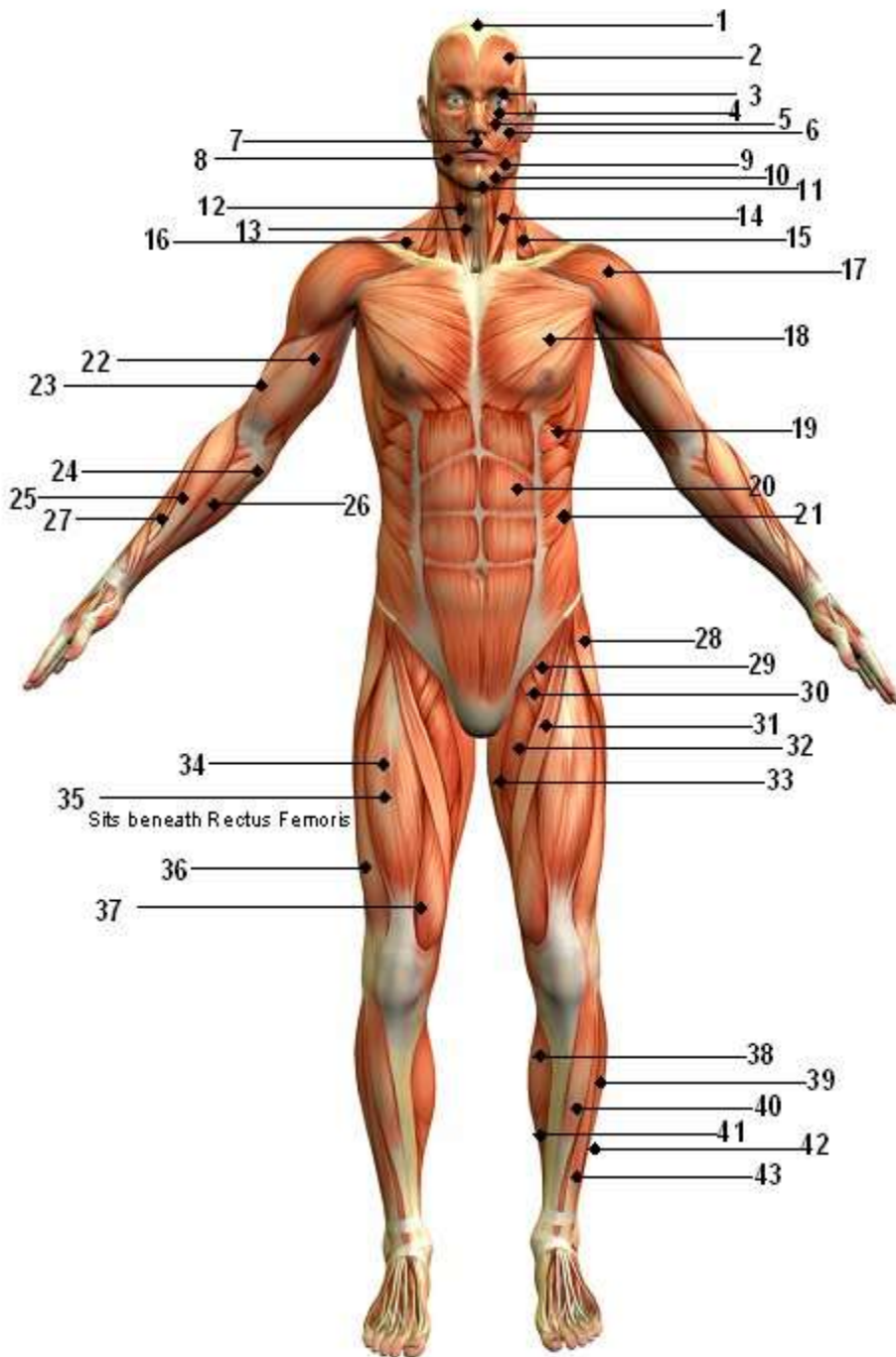

- 11. Mentalis
- 12. Omohyoid
- 13. Sternohyoid
- 14. Sternal Head of Sternocleidomastoid
- 15. Scalene
- 16. Trapezius
- 17. Deltoid
- 18. Pectoralis Major
- 19. Serratus Anterior
- 20. Rectus Abdominus

Anterior



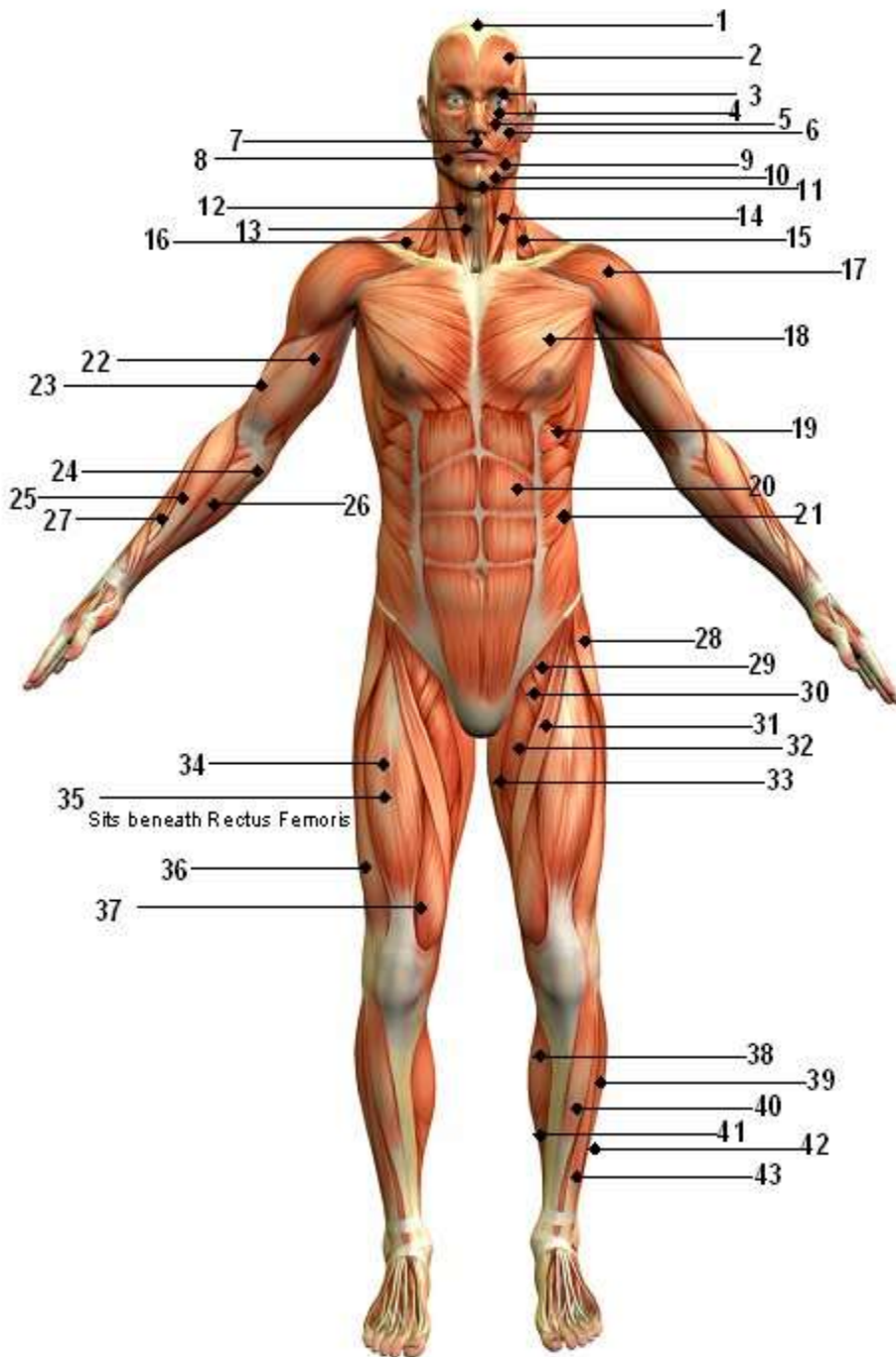

- 21. External Abdominal Oblique
- 22. Biceps Brachii
- 23. Brachialis
- 24. Pronator Teres
- 25. Brachioradialis
- 26. Flexor Carpi Radialis
- 27. Extensor Carpi Radialis
- 28. Tensor Fasciae Latae
- 29. Iliopsoas
- 30. Pectini

Anterior



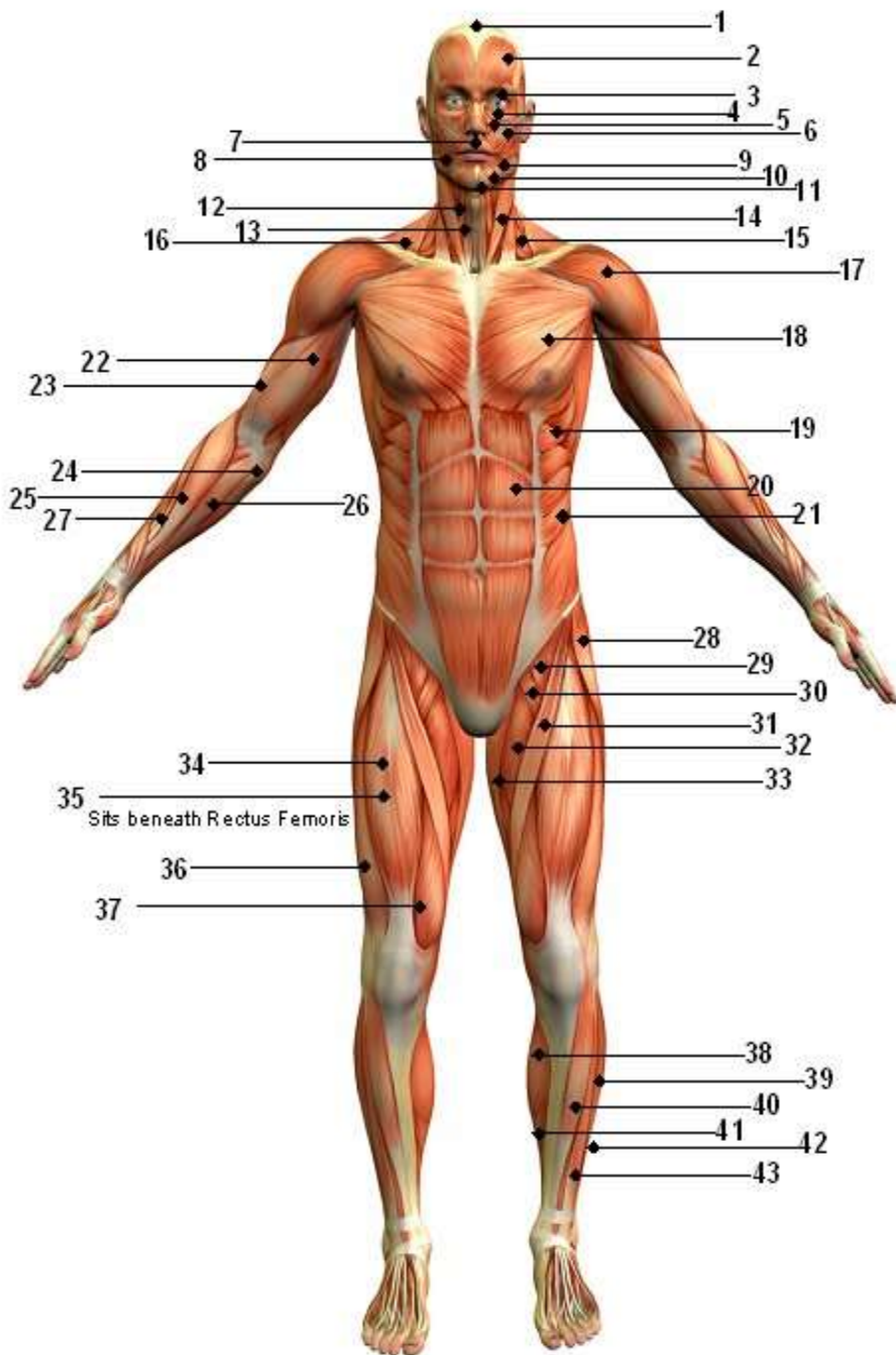

- 31. Sartorius
- 32. Adductor Longus
- 33. Gracillis
- 34. Rectus Femoris
- 35. Vastus Intermedius
- 36. Vastus Lateralis
- 37. Vastus Medialis
- 38. Gastrocnemius
- 39. Peroneus Longus
- 40. Tibialis Anterior

Anterior



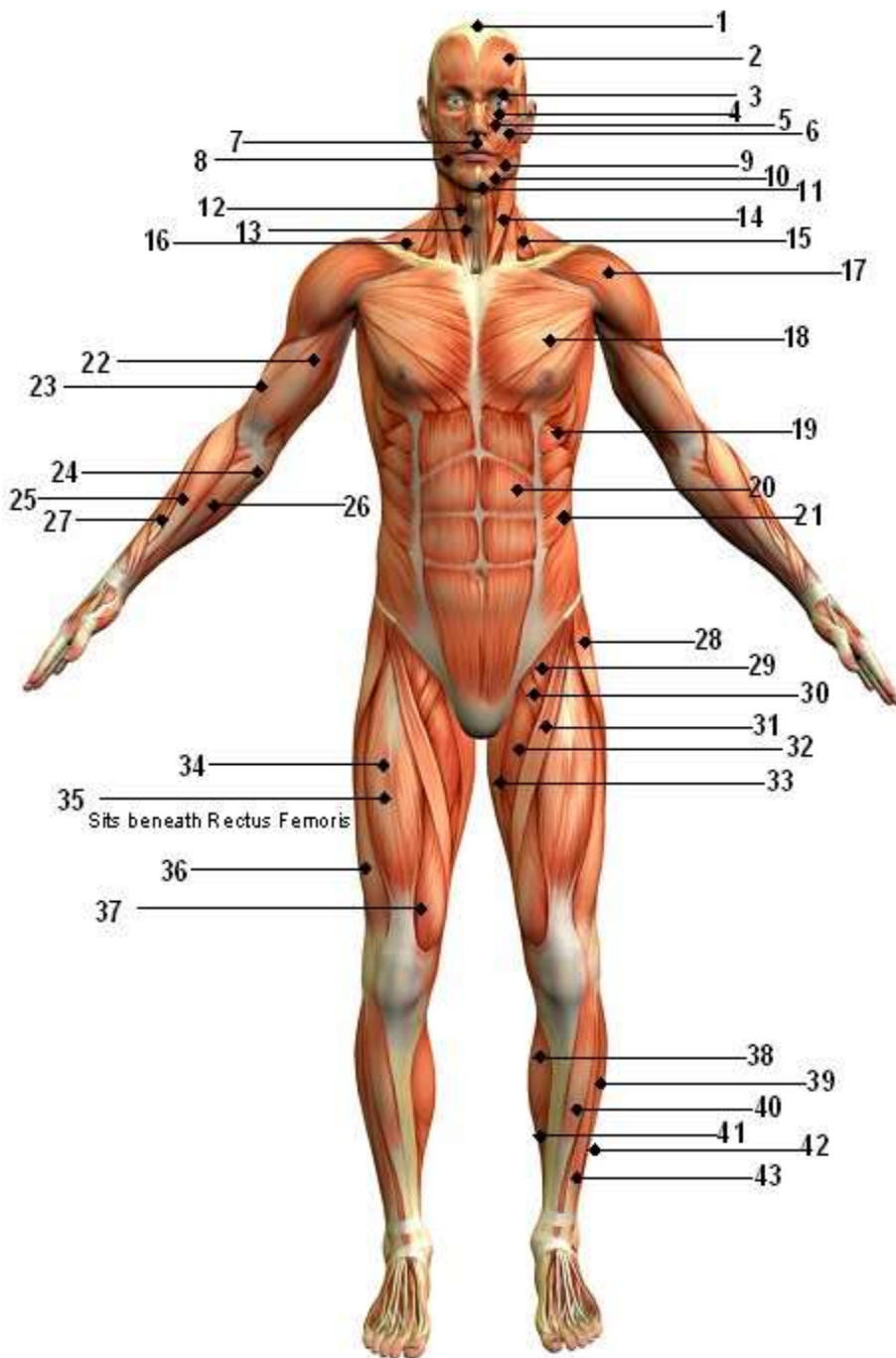

41. Soleus

42. Peroneus Brevis

43. Extensor Digitorum Longus

Muscular System Anatomy

Posterior

Posterior

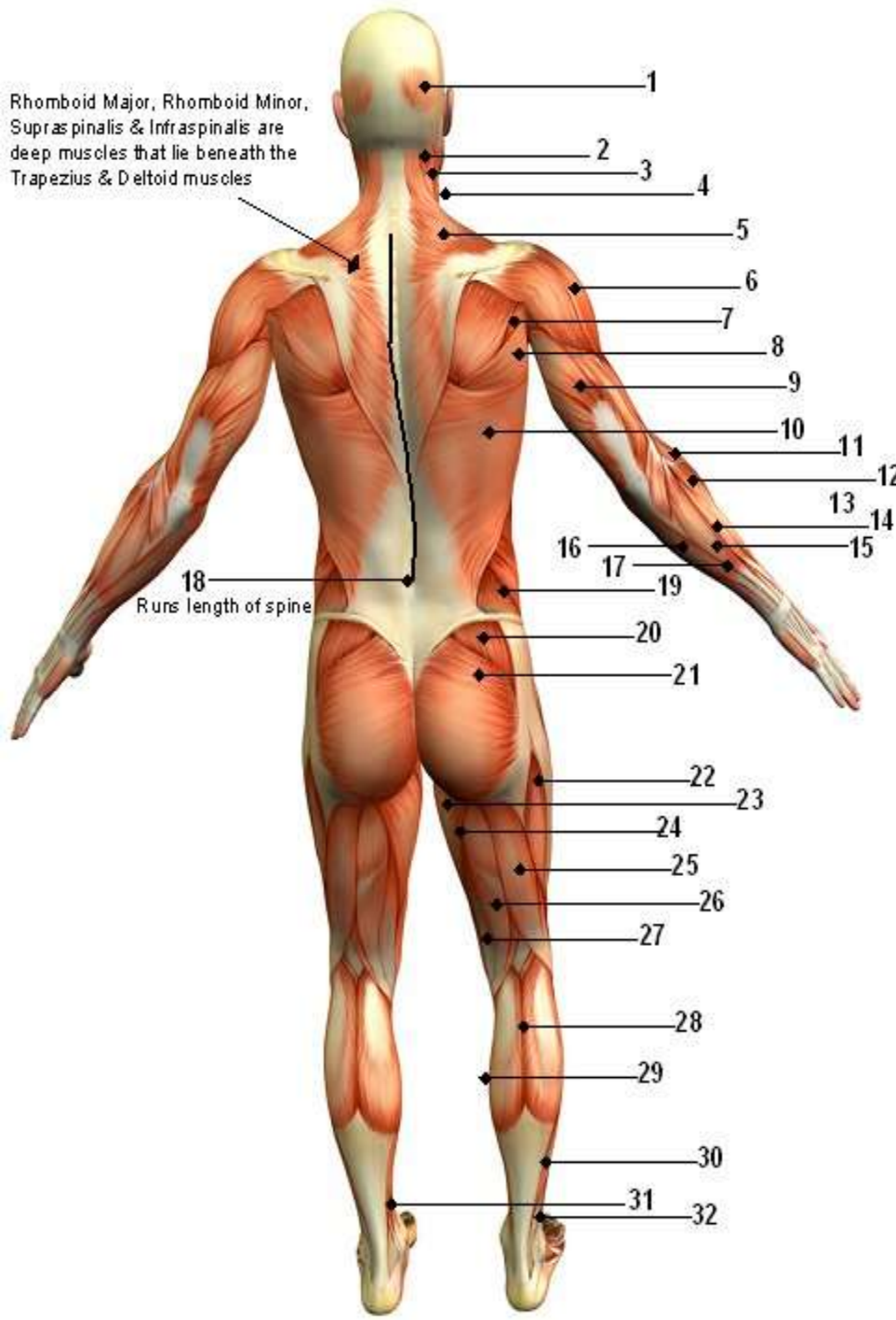

1. Occipitalis
2. Semispinalis Capitis
3. Splenius Capitis
4. Sternocleidomastoid
5. Trapezius
6. Deltoid
7. Teres Minor
8. Teres Major
9. Triceps Brachii
10. Latissimus Dorsi

Posterior

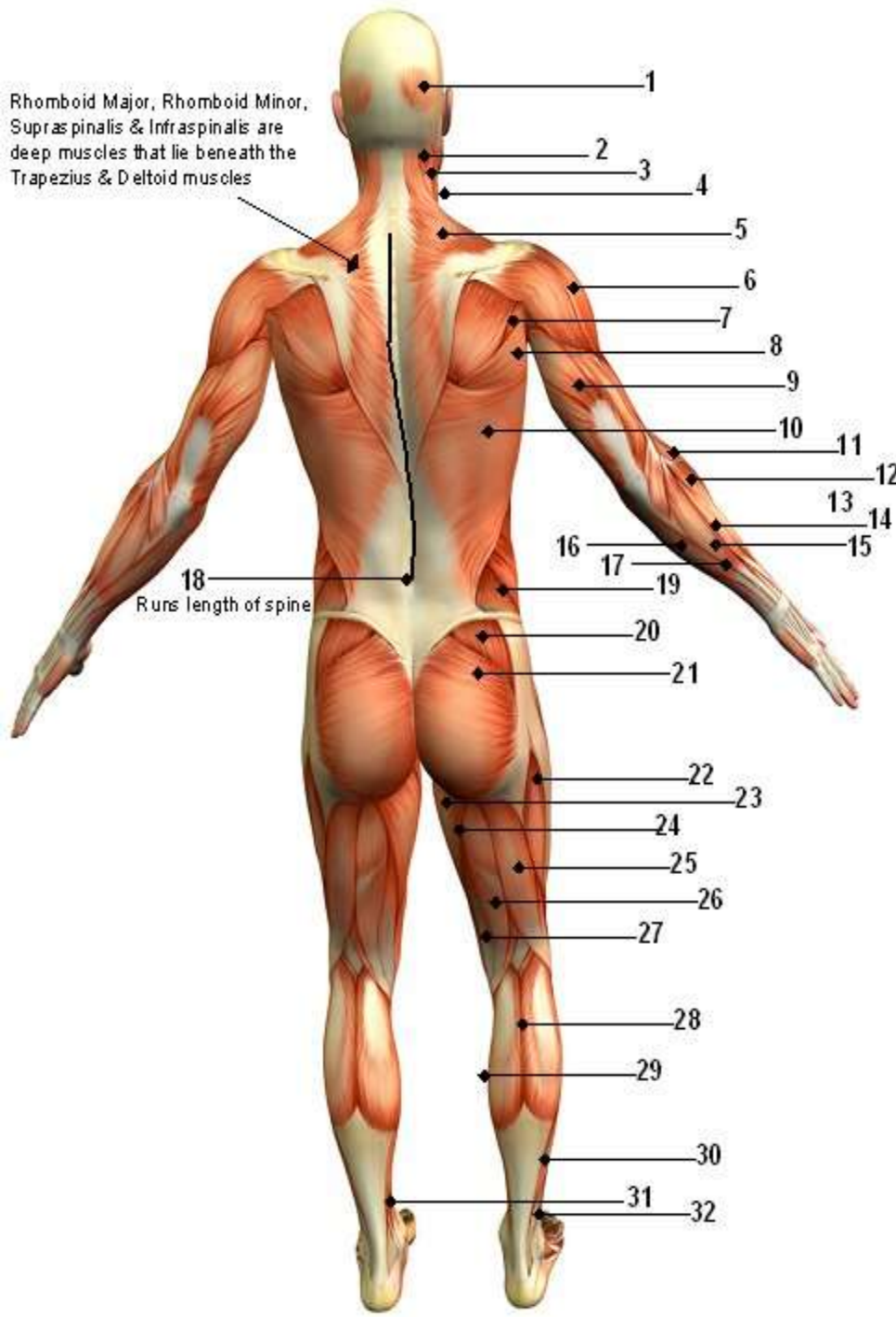

- 11. Brachioradialis
- 12. Extensor Carpi Radialis Longus
- 13. Anconeus
- 14. Extensor Carpi Radialis Brevis
- 15. Extensor Digitorum
- 16. Flexor Carpi Ulnaris
- 17. Extensor Carpi Ulnaris
- 18. Erector Spinae
- 19. Internal & External Oblique
- 20. Gluteus Medius & Minimus



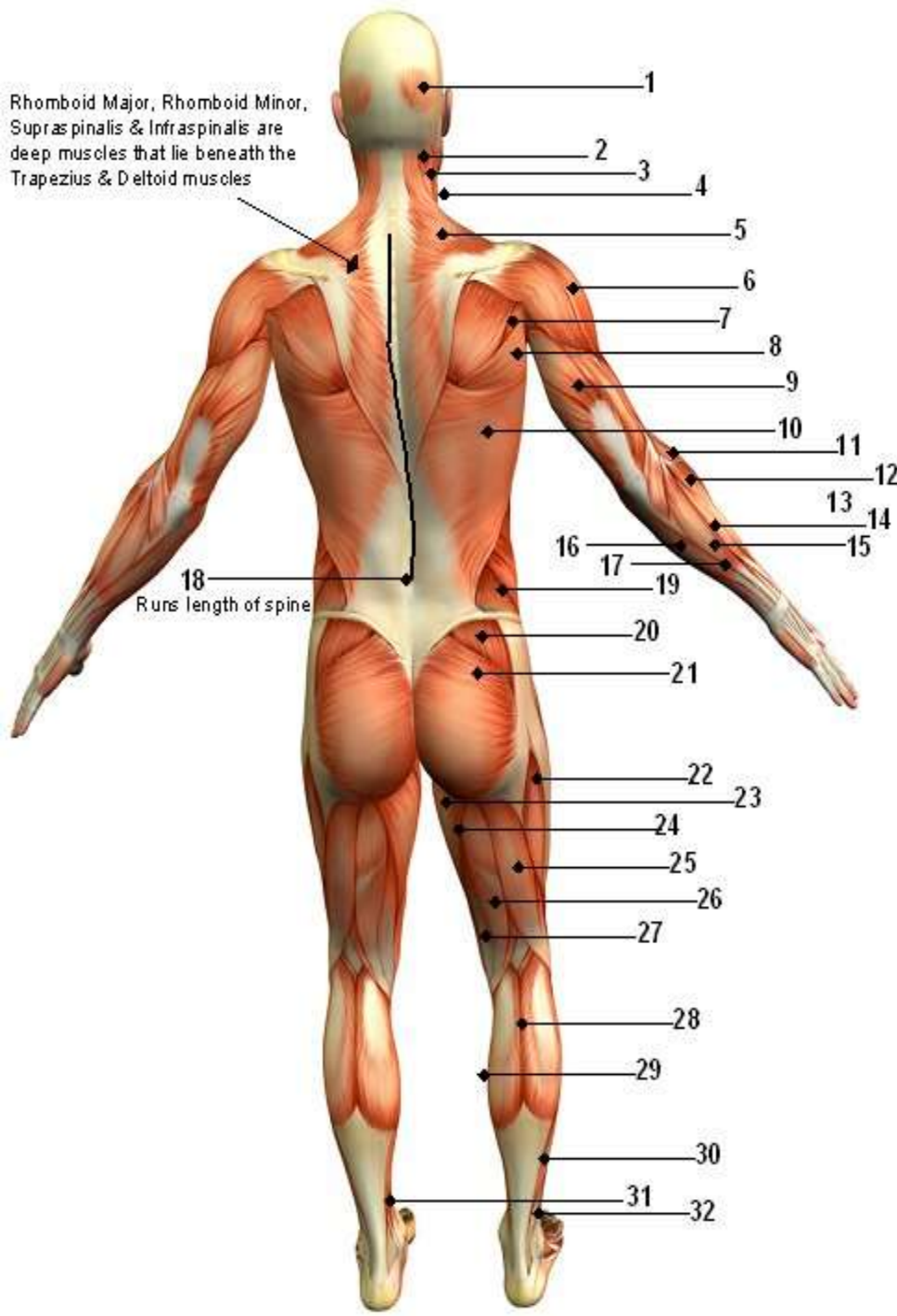

Posterior

- 21. Gluteus Maximus
- 22. Vastus Lateralis
- 23. Gracillis
- 24. Adductor Magnus
- 25. Biceps Femoris
- 26. Semitendinosus
- 27. Semimembranosus
- 28. Gastrocnemius
- 29. Soleus
- 30. Peronius Longus



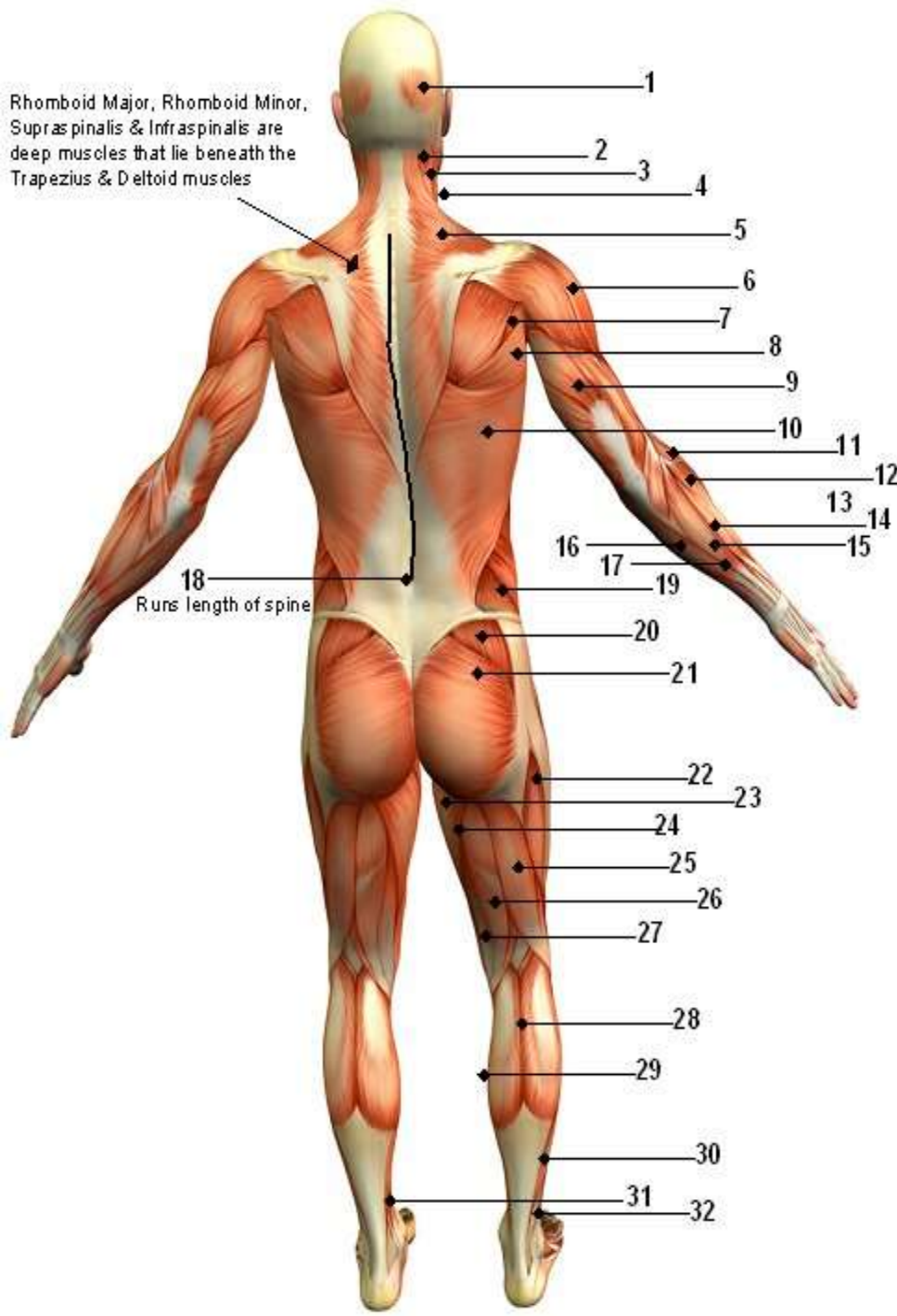

Posterior

- 31. Flexor Digitorum Longus
- 32. Extensor Digitorum Longus